

MEDICAL POLICY STATEMENT INDIANA MARKETPLACE PLANS Policy Name Policy Number Date Effective Facet Medial Branch MM-0158 07/01/2019 Nerve Blocks Policy Type MEDICAL Administrative Pharmacy Reimbursement

Medical Policy Statement prepared by CSMG Co. and its affiliates (including CareSource) are derived from literature based on and supported by clinical guidelines, nationally recognized utilization and technology assessment guidelines, other medical management industry standards, and published MCO clinical policy guidelines. Medically necessary services include, but are not limited to, those health care services or supplies that are proper and necessary for the diagnosis or treatment of disease, illness, or injury and without which the patient can be expected to suffer prolonged, increased or new morbidity, impairment of function, dysfunction of a body organ or part, or significant pain and discomfort. These services meet the standards of good medical practice in the local area, are the lowest cost alternative, and are not provided mainly for the convenience of the member or provider. Medically necessary services also include those services defined in any Evidence of Coverage documents, Medical Policy Statements, Provider Manuals, Member Handbooks, and/or other policies and procedures.

Medical Policy Statements prepared by CSMG Co. and its affiliates (including CareSource) do not ensure an authorization or payment of services. Please refer to the plan contract (often referred to as the Evidence of Coverage) for the service(s) referenced in the Medical Policy Statement. If there is a conflict between the Medical Policy Statement and the plan contract (i.e., Evidence of Coverage) will be the controlling document used to make the determination.

Table of Contents

Α.	Subject	. 2
	Background	
	Definitions	
	Policy	
	Conditions of Coverage	
	Related Polices/Rules	
	Review/Revision History	
	References	

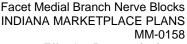



Facet Medial Branch Nerve Blocks

B. Background

Interventional procedures for management of acute and chronic pain are part of a comprehensive pain management care plan that incorporates conservative treatment in a multimodality approach. Multidisciplinary treatments include promoting patient self-management and aim to reduce the impact of pain on a patient's daily life, even if the pain cannot be relieved completely. Interventional procedures for the management of pain unresponsive to conservative treatment should be provided only by physicians qualified to deliver these health services.

Facet medial branch nerve blocks are one of the methods to diagnose and treat posterior biomechanical pain of the back which predominantly does not have a strong radicular component. Evidence supports the use of a Facet Medial Branch Nerve Block as a diagnostic tool to identify the cause of pain and as an option for providing short term pain relief with the use of certain medications. A presumptive diagnosis of facet joint pain is made clinically. Evaluations include response to facet loading on physical examination, and plain radiography or axial imaging indicating facet hypertrophy localized to the painful region. This may be confirmed by relief of pain through injection of local anesthetic to the medial branches of the posterior rami of the dorsal spinal nerves supplying the proposed facet joint(s). Pain is predominantly axial and, with the possible exception of facet joint cysts, not associated with radiculopathy or neurogenic claudication. There must be no non-facet pathology that could explain the source of the patient's pain, such as fracture, tumor, infection, or significant deformity. Facet medial branch nerve blocks may be performed at the targeted joint itself, one joint above and one joint below on the same side, or bilaterally per treatment session. Facet medial branch nerve block injections should be performed with imaging guidance.

In the diagnostic phase, a patient receives injection of short-acting local anesthetic agent to identify the pain generator. For those whose pain recurs and persists to a moderate-severe degree after positive diagnostic facet injection, interventional options may include a facet neurotomy which ablates the nerve, or facet medial branch nerve block injection(s), once the diagnostic phase is completed.

The evidence for cervical spine facet medial branch nerve block injections is fair. Available literature for thoracic spine facet medial branch nerve block injections shows Level II scientific evidence (criteria as described by the Agency for Healthcare Research and Quality [AHRQ] and the US Preventative Services Task Force [USPSTF]) for diagnostic accuracy in 3 studies with a total of less than 200 subjects. For additional injections, three reports exist with 76% to 90% achieving relief at 12 months, but without placebo controls. Evidence is Level I or II-1 for diagnostic lumbar facet medial branch nerve block injections and good for lumbar facet medial branch nerve block injections in 11 randomized trials.



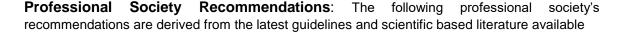

American College of Physicians (ACP) & American Pain Society (APS) (October 2007)

Diagnosis and Treatment of Low Back Pain: A Joint Clinical Practice Guideline from the American College of Physicians and the American Pain Society.

- Clinicians should conduct a focused history and physical examination to help place patients
 with low back pain into 1 of 3 broad categories: nonspecific low back pain, back pain
 potentially associated with radiculopathy or spinal stenosis, or back pain potentially
 associated with another specific spinal cause. The history should include assessment of
 psychosocial risk factors, which predict risk for chronic disabling back pain
- Clinicians should not routinely obtain imaging or other diagnostic tests in patients with nonspecific low back pain
- Clinicians should perform diagnostic imaging and testing for patients with low back pain when severe or progressive neurologic deficits are present or when serious underlying conditions are suspected on the basis of history and physical examination
- Clinicians should evaluate patients with persistent low back pain and signs or symptoms
 of radiculopathy or spinal stenosis with magnetic resonance imaging (preferred) or
 computed tomography only if they are potential candidates for surgery or epidural steroid
 injection
- Clinicians should provide patients with evidence-based information on low back pain with regard to their expected course, advise patients to remain active, and provide information about effective self-care options
- For patients with low back pain, clinicians should consider the use of medications with proven benefits in conjunction with back care information and self-care. Clinicians should assess severity of baseline pain and functional deficits, potential benefits, risks, and relative lack of long-term efficacy and safety data before initiating therapy. For most patients, first-line medication options are acetaminophen or nonsteroidal anti-inflammatory drugs
- For patients who do not improve with self-care options, clinicians should consider the
 addition of nonpharmacological therapy with proven benefits—for acute low back pain,
 spinal manipulation; for chronic or subacute low back pain, intensive interdisciplinary
 rehabilitation, exercise therapy, acupuncture, massage therapy, spinal manipulation, yoga,
 cognitive-behavioral therapy, or progressive relaxation

American College of Physicians (ACP) (April 2017)

The ACP's recommendations for Noninvasive Treatments for Acute, Subacute and Chronic Low Back Pain: A Clinical Practice Guideline are as follows:

- Clinicians and patients should select nonpharmacological treatment with superficial heat (moderate-quality evidence), massage, acupuncture, or spinal manipulation (low-quality evidence). If pharmacologic treatment is desire, clinicians and patients should select nonsteroidal anti-inflammatory drugs or skeletal muscle relaxants (moderate-quality evidence)
- Clinicians and patients should initially select nonpharmacological treatment with exercise, multidisciplinary rehabilitation, acupuncture, mindfulness-based stress reduction, tai chi, yoga, motor control exercise, progressive relation, electromyography biofeedback, low – level laser therapy, operant therapy, cognitive behavioral therapy or spinal manipulation



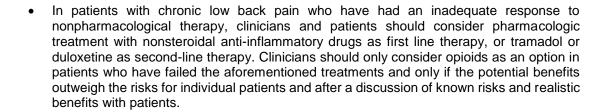

C. Definitions

- A zygapophyseal (aka facet) joint "level" refers to the zygapophyseal joint or the two
 medial branch (MB) nerves that innervate that zygapophyseal joint
- Diagnostic medial branch nerve block refers to the diagnosis" of facet-mediated pain requiring the establishment of pain relief following medial branch blocks (MBB) or intraarticular injections (IA). Neither physical exam nor imaging has adequate diagnostic power to confidently distinguish the facet joint as the pain source
- A "session" is defined as all injections/blocks/RF procedures performed on one day and includes medial branch blocks (MBB), intraarticular injections (IA), facet cyst ruptures, and radiofrequency (RF) ablations.
- Conservative therapy is a multimodality plan of care. Multimodality care plans include BOTH of the following:
 - Active conservative therapies such as physical therapy, occupational therapy, a physician supervised home exercise program (HEP), or chiropractic care
 - Home Exercise Program (HEP): includes two components that are both required to meet CareSource policy for completion of conservative therapy:
 - Information provided for an exercise prescription and/or plan documented in the medical record AND follow up documented in the medical record with member with information provided regarding completion of HEP (after suitable six (6) week period), or inability to complete HEP due to a stated physical reason- i.e. increased pain, inability to physically perform exercises. (Patient inconvenience or noncompliance without explanation does not constitute "inability to complete")
 - Passive conservative therapies such as rest, ice, heat, medical devices, acupuncture, TENS unit, prescription medications.
 - If a TENS unit is part of the care plan, the frequency of use, and duration of use with dates must be documented in the medical record. General statements in the medical record such as "Patient has a TENS unit" do not document use, and will not suffice to meet this policy criterion.
- A TENS unit is a Transcutaneous Electrical Nerve Stimulator is a durable medical
 equipment device dispensed by prescription. It use, frequency, duration, and start dates
 must be documented in the medical record to be considered part of conservative therapy
 during the period of prior authorization request.
- A "successful" DIAGNOSTIC facet medial branch nerve block injection in this policy is defined as an injection that achieves greater than 50% reduction in pain within the duration of effectiveness for the anesthetic used.
- A "successful" THERAPEUTIC facet medial branch nerve block injection in this
 policy is defined as an injection that achieves greater than 50% reduction in pain for at
 least 3 months.



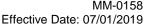



D. Policy

- I. A prior authorization (PA) is required for each facet medial branch nerve block injection for pain management. Documentation, including dates of service, for conservative therapies are not required for PA, but must be available upon request.
 - A. Facet Medial Branch Nerve Block Injections are indicated when ALL of the following criteria are met:
 - 1. A thorough history and physical exam documenting cause of the pain if known, duration of symptoms, severity, exacerbating factors, abnormal physical and diagnostic findings and prior conservative treatment measures.
 - 2. Relevant imaging studies of the painful spinal region were completed within the 36 months prior to the date of this request and there is no non-facet pathology that could explain the source of the patient's pain, such as fracture, tumor, infection, or significant deformity
 - 3. Spine pain is predominantly axial and non-radiating and located in the cervical, thoracic, or lumbar spine. If pain is pseudo-radicular, the contemporaneous medical record must so state this finding:
 - 1.1 ACTIVE conservative therapy as part of a multimodality comprehensive approach is addressed in the patient's care plan with documentation in the medical record that includes at least ONE of the following:
 - a. The patient has received ACTIVE conservative therapy lasting for six (6) weeks or more within the past six (6) months including ONE of the following:
 - (1) Physical therapy
 - (2) Occupational therapy
 - (3) A physician supervised home exercise program (HEP) as defined in CareSource policy
 - (4) Chiropractic care
 - b. Or, the medical record documents at least **ONE of the following** exceptions to the 6 weeks ACTIVE conservative therapy requirement in the past 6 months:
 - (1) At least moderate pain with significant functional loss at work or home
 - (2) Severe pain unresponsive to outpatient medical management
 - (3) Inability to tolerate non-surgical, non-injection care due to co-existing medical condition(s)
 - (4) Prior successful injections for same specific condition with relief of at least 3 months' duration.
 - 1.2 PASSIVE conservative therapy as part of a multimodality comprehensive approach is addressed in the patient's care plan with documentation in the medical record lasting for six (6) weeks or more within the past six (6) months including ONE of the following:
 - a. rest
 - b. ice
 - c. heat
 - d. medical devices
 - e. acupuncture
 - TENS unit use as defined in CareSource policy
 - g. Pain medications (RX or OTC) such as: non-steroidal anti-inflammatory drugs (NSAIDS), acetaminophen. Opiod narcotics are not required for consideration.



- B. Dual MBBs (a series of two MBBs) are necessary to diagnose facet pain due to the unacceptably high false positive rate of single MBB injections.
 - A second confirmatory MBB is allowed if documentation indicates the first MBB
 produced significant relief of primary (index) pain ≥ 50% as evidenced by
 documented functional improvement, increased range of motion, a decreased
 requirement for pain medications and duration of relief is consistent with the agent
 employed
- C. A maximum of six (6) facet injection sessions inclusive of medial branch blocks, intraarticular injections, and facet cyst rupture and facet medial branch neurtomies may be performed per rolling 12 months in the cervical/thoracic spine and six (6) in the lumbar spine.
- D. Neither conscious sedation nor Monitored Anesthesia Care (MAC) is routinely necessary for intra-articular facet joint injections or medial branch blocks and are not routinely reimbursable. Individual consideration may be given for payment in rare unique circumstances if the medical necessity of sedation is unequivocal and clearly documented.

Patients with indwelling implanted spinal cord stimulators or pain pumps should have a device interrogation report submitted with medical records for a prior authorization request for proposed interventional pain injections. If a device is not functioning properly, an escalation in pain may warrant evaluation and management of the implanted device.

III. Inconclusive or Non-Supportive Evidence

Facet medial branch nerve block injections are unproven for the treatment of chronic spinal pain and routine, periodic injections will not be authorized for management of chronic pain.

Intra-articular facet joint injection for neck and back pain has limited evidence and the efficacy not established. Intra-articular facet joint injection is a third option for managing axial back pain, however due to poor evidence for efficacy facet joint injections are therefore not covered. Intra-articular facet joint injections also do not qualify as diagnostic information for a future proposed neurotomy.

E. Conditions of Coverage

F. Related Polices/Rules Pain Management PY-0435

G. Review/Revision History

		ACTION
	DATE	ACTION
Date Issued	01/27/2015	
Date Revised	03/20/2019	Annual Update: Removed "start and end dates". Addition of PA clarification documentation requirements. Addition of criteria: H & P, relevant imaging studies, 50% reduction in pain. Changed benefit limit to six injection sessions.
Date Effective	07/01/2019	



H. References

- R. Chou, A. Qaseem, V. Snow, D. Casey, J. T. Cross, Jr., P. Shekelle, et al., "Diagnosis and treatment of low back pain: a joint clinical practice guideline from the American College of Physicians and the American Pain Society," Ann Intern Med, vol. 147, pp. 478-91, Oct 2 2007
- 2. R. Chou, R. Deyo, et al., "Nonpharmacologic Therpies for Low Back Pain: A Systematic Reivew for an American College of Physicians Clinical Practice Guideline," Ann Intern Med, vol. 166, pp. 493-505, April 4, 2017
- 3. R. Chou, J. D. Loeser, D. K. Owens, R. W. Rosenquist, S. J. Atlas, J. Baisden, *et al.*, "Interventional therapies, surgery, and interdisciplinary rehabilitation for low back pain: an evidence-based clinical practice guideline from the American Pain Society," *Spine*, vol. 34, pp. 1066-1077, 2009.
- 4. L. Manchikanti, S. Abdi, S. Atluri, R. M. Benyamin, M. V. Boswell, R. M. Buenaventura, *et al.*, "An update of comprehensive evidence-based guidelines for interventional techniques in chronic spinal pain. Part II: guidance and recommendations," *Pain Physician*, vol. 16, pp. S49-283, Apr 2013.
- 6. L. Manchikanti, F. J. Falco, V. Singh, R. M. Benyamin, G. B. Racz, S. Helm, 2nd, et al., "An update of comprehensive evidence-based guidelines for interventional techniques in chronic spinal pain. Part I: introduction and general considerations," *Pain Physician*, vol. 16, pp. S1-48, Apr 2013.
- M. V. Boswell, L. Manchikanti, A. D. Kaye, S. Bakshi, C. G. Gharibo, S. Gupta, et al., "A Best-Evidence Systematic Appraisal of the Diagnostic Accuracy and Utility of Facet (Zygapophysial) Joint Injections in Chronic Spinal Pain," Pain Physician, vol. 18, pp. E497-533, Jul-Aug 2015.
- 8. F. J. Falco, S. Datta, L. Manchikanti, N. Sehgal, S. Geffert, V. Singh, *et al.*, "An updated review of the diagnostic utility of cervical facet joint injections," *Pain Physician*, vol. 15, pp. E807-38, Nov-Dec 2012.
- 9. L. Manchikanti, M. V. Boswell, V. Singh, R. Derby, B. Fellows, F. J. Falco, *et al.*, "Comprehensive review of neurophysiologic basis and diagnostic interventions in managing chronic spinal pain," *Pain physician*, vol. 12, pp. E71-120, Jul-Aug 200
- 10. R. Marks, "Distribution of pain provoked from lumbar facet joints and related structures during diagnostic spinal infiltration," *Pain*, vol. 39, pp. 37-40, Oct 1989.
- 11. F. J. Falco, L. Manchikanti, S. Datta, B. W. Wargo, S. Geffert, D. A. Bryce, *et al.*, "Systematic review of the therapeutic effectiveness of cervical facet joint interventions: an update," *Pain Physician*, vol. 15, pp. E839-68, Nov-Dec 2012.
- L. Manchikanti, V. Singh, F. J. Falco, K. A. Cash, and B. Fellows, "Comparative outcomes of a 2-year follow-up of cervical medial branch blocks in management of chronic neck pain: a randomized, double-blind controlled trial," *Pain Physician*, vol. 13, pp. 437-50, Sep-Oct 2010.
- 13. S. West, V. King, T. S. Carey, K. N. Lohr, N. McKoy, S. F. Sutton, et al., "Systems to rate the strength of scientific evidence," *Evid Rep Technol Assess (Summ)*, pp. 1-11, Mar 2002.
- R. P. Harris, M. Helfand, S. H. Woolf, K. N. Lohr, C. D. Mulrow, S. M. Teutsch, et al., "Current methods of the US Preventive Services Task Force: a review of the process," Am J Prev Med, vol. 20, pp. 21-35, Apr 2001.
- 15. L. Manchikanti, V. Singh, F. J. Falco, K. A. Cash, and V. Pampati, "Effectiveness of thoracic medial branch blocks in managing chronic pain: a preliminary report of a randomized, double-blind controlled trial," *Pain Physician*, vol. 11, pp. 491-504, Jul-Aug 2008.
- 16. L. Manchikanti, V. Singh, F. J. Falco, K. A. Cash, V. Pampati, and B. Fellows, "Comparative effectiveness of a one-year follow-up of thoracic medial branch blocks in management of chronic thoracic pain: a randomized, double-blind active controlled trial," *Pain Physician*, vol. 13, pp. 535-48, Nov-Dec 2010.



Facet Medial Branch Nerve Blocks INDIANA MARKETPLACE PLANS MM-0158

Effective Date: 07/01/2019

- 17. L. Manchikanti, V. Singh, F. J. Falco, K. A. Cash, V. Pampati, and B. Fellows, "The role of thoracic medial branch blocks in managing chronic mid and upper back pain: a randomized, double-blind, active-control trial with a 2-year followup," *Anesthesiol Res Pract*, vol. 2012, p. 585806, 2012.
- 18. L. Manchikanti, S. Datta, S. Gupta, R. Munglani, D. A. Bryce, S. P. Ward, *et al.*, "A critical review of the American Pain Society clinical practice guidelines for interventional techniques: part 2. Therapeutic interventions," *Pain physician*, vol. 13, pp. E215-64, Jul-Aug 2010.
- 19. F. J. Falco, L. Manchikanti, S. Datta, N. Sehgal, S. Geffert, O. Onyewu, *et al.*, "An update of the systematic assessment of the diagnostic accuracy of lumbar facet joint nerve blocks," *Pain Physician*, vol. 15, pp. E869-907, Nov-Dec 2012.
- L. Manchikanti, V. Singh, F. J. Falco, K. A. Cash, and V. Pampati, "Evaluation of lumbar facet joint nerve blocks in managing chronic low back pain: a randomized, double-blind, controlled trial with a 2-year follow-up," *Int J Med Sci*, vol. 7, pp. 124-35, 2010.
- 21. F. J. Falco, L. Manchikanti, S. Datta, N. Sehgal, S. Geffert, O. Onyewu, *et al.*, "An update of the effectiveness of therapeutic lumbar facet joint interventions," *Pain Physician*, vol. 15, pp. E909-53, Nov-Dec 2012.
- 22. I. Medtronic, Medtronic Patient Programmer 37746. Pain therapy user manual for neurostimulation system models 37702, 37711, 37713, 37701, 37712, 37714, 37703, 37704, 37022. Minneapolis, MN: Medtronic, 2012.
- 23. S. Datta, M. Lee, F. J. Falco, D. A. Bryce, and S. M. Hayek, "Systematic assessment of diagnostic accuracy and therapeutic utility of lumbar facet joint interventions," *Pain Physician*, vol. 12, pp. 437-60, Mar-Apr 2009.
- 24. S. P. Cohen, J. Y. Moon, C. M. Brummett, R. L. White, and T. M. Larkin, "Medial Branch Blocks or Intra-Articular Injections as a Prognostic Tool Before Lumbar Facet Radiofrequency Denervation: A Multicenter, Case-Control Study," *Reg Anesth Pain Med*, vol. 40, pp. 376-83, Jul-Aug 2015.

The Medical Policy Statement detailed above has received due consideration as defined in the Medical Policy Statement Policy and is approved.

Independent medical review - 2/2018

